Oftalmologia



Unilateral intravitreal dexamethasone implant for diabetic macular edema: effect in the contralateral eye

Implante de dexametasona intravítreo unilateral no edema macular diabético: efeito no olho contralateral

Alicia Pareja-Ríos¹, Sergio Bonague-González²

- 1. Department of Ophthalmology, University Hospital of the Canary Islands, Santa Cruz de Tenerife, Spain.
- 2. Wooptix S.L, Santa Cruz de Tenerife, Spain.

ABSTRACT | We describe three patients who had previous heart diseases and nonproliferative diabetic retinopathy with clinically significant diabetic macular edema. They underwent unilateral dexamethasone intravitreal implantation. Without ophthalmological treatment in the fellow eye, patients showed marked bilateral improvement in best-corrected visual acuity, optical coherence images, and macular thickness values. These findings provide evidence of the bilateral effect of dexamethasone intravitreal implantation, which may be clinically useful in patients for whom the systemic effects of the drug may affect their general health.

Keywords: Dexamethasone/administration & dosage; Macular edema; Intravitreal injections; Diabetic retinopathy; Diabetes mellitus; Humans; Case report

RESUMO | Descrevemos três pacientes que tiveram doenças cardíacas prévias e retinopatia diabética não proliferativa com edema macular diabético clinicamente significativo. Eles foram submetidos a implante intravítreo de dexametasona unilateral. Sem tratamento oftalmológico no olho contralateral, os pacientes apresentaram uma melhora bilateral significativa na melhor acuidade visual corrigida, nas imagens de coerência óptica e nos valores da espessura macular. Esses achados fornecem evidências sobre o efeito bilateral do implante intravítreo de dexametasona, que pode ser clinicamente útil em pacientes para os quais os efeitos sistêmicos da droga possam afetar a saúde geral do paciente.

Descritores: Dexametasona/administração & dosagem; Edema macular; Injeções intravítreas; Retinopatia diabética; Diabetes mellitus; Humanos; Relatos de casos

Submitted for publication: January 16, 2019 Accepted for publication: May 14, 2019

Funding: This study received no specific financial support.

Disclosure of potential conflicts of interest: None of the authors have any potential conflicts of interest to disclose.

Corresponding author: Alicia Pareja-Ríos. E-mail: aparejar@gmail.com

INTRODUCTION

The sustained-delivery 0.7 mg dexamethasone (DEX) intravitreal implant (Ozurdex, Allergan, Inc., Irvine, CA, USA) is an intravitreal corticosteroid that provides controlled release of dexamethasone from an inactive biodegradable polymer matrix. It has been shown to support the resolution of diabetic macular edema (DME) and to significantly improve best-corrected visual acuity (BCVA)⁽¹⁾. These findings are especially evident during early stages of treatment⁽²⁾.

Treatment with the DEX implant does not affect glycated hemoglobin (HbA1c) or renal function (creatinine) but produces a slight increase in the lipid profile of patients with diabetes for up to 15 months after treatment⁽³⁾. Because this increase is greater in patients with bilateral DEX implant injections⁽³⁾, it may be useful to explore the effect of a single unilateral injection on the fellow eye.

CASE REPORT

Three patients with DME were referred to the University Hospital of the Canary Islands for evaluation. All received treatment with unilateral DEX implantation.

Patient 1 was a 66-year-old woman with a 17-year history of type 2 diabetes (DM2). Her medical history included irregular glycemic control, obesity with a body mass index (BMI) of 36.1, arterial hypertension, and three coronary bypass surgeries. The patient was taking metformin, insulin and acenocoumarin. Ophthalmic examination revealed bilateral cataracts and severe non-proliferative diabetic retinopathy (NPDR) with clinically significant DME. Her BCVA was 20/400 in the right eye and 20/50 in the left eye. DEX implantation was indicated unilaterally in the right eye. Figures 1 and 2 show optical

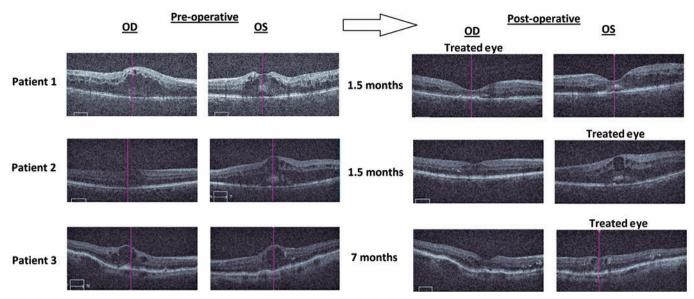

Figure 1. Optical coherence images of both eyes before and after unilateral dexamethasone intravitreal implantation.

coherence images (OCT) and macular thickness before and 1.5 months after treatment, when BCVA improved to 20/50 in the right eye and 20/40 in the left eye. Her HbA1c levels were 8.2% and 8.1% at 3 months before and 1 month after DEX implantation, respectively.

Patient 2 was a 68-year-old man with a 22-year history of DM2. His medical history included regular glycemic control, arterial hypertension under treatment, obesity with a BMI of 35, dyslipidemia with statins, cardiomyopathy with previous acute myocardial infarction and coronary stents, and stopped smoking 10 years prior to the case. The patient was taking metformin. Ophthalmic examination revealed bilateral cataracts and severe NPDR with clinically significant DME. His BCVA was 20/40 in the right eye and 20/100 in the left eye. DEX implantation was indicated unilaterally in the left eye. Figures 1 and 2 show OCT images and macular thickness before and 1.5 months after treatment, when BCVA improved to 20/29 in the right eye and 20/67 in the left eye. His HbA1c levels were 7.5% and 7.7% at 5 months before and 3 months after DEX implantation, respectively.

Patient 3 was an 83-year-old woman with a 35-year history of DM2. Her medical history included regular glycemic control, osteoporosis, arterial hypertension, obesity with a BMI of 31, hypercholesterolemic dyslipidemia, cardiomyopathy with previous acute myocardial infarction, and coronary angioplasty. The patient was taking insulin, acetylsalicylic acid, and nepafenac.

Ophthalmic examination showed a recent bilateral cataract surgery performed 6 months prior to this case, as well as moderate NPDR with clinically significant DME. Her BCVA was 20/100 in the right eye and 20/67 in the left eye. DEX implantation was indicated unilaterally in the left eye. Figures 1 and 2 show OCT images and macular thickness before and 7 months after treatment, when BCVA improved to 20/40 in the right eye and 20/33 in the left eye. Her HbA1c levels were 8.9% and 8.4% at 6 months before and 6 months after DEX implantation, respectively.

DISCUSSION

Other studies have described the effects of intravitreal preparations, such as bevacizumab, ranibizumab, and triamcinolone, on DME in the contralateral eye(4,5). In the case of DEX implants, although the effects on the contralateral eye have been shown in patients with noninfectious uveitis(6,7), there has only been a single report on the positive effect of DEX implantation in the contralateral eye in a patient with DME⁽⁸⁾. In the present report, we have described this finding in three additional patients, which increases the clinical evidence supporting the potential bilateral benefit of unilateral treatment with DEX implantation. Specifically, we have shown a reduction in macular thickness and enhancement in BCVA in the contralateral eye, as shown in figures 1 and 2. This effect could be useful in the treatment of some patients as the possible complications of an additional

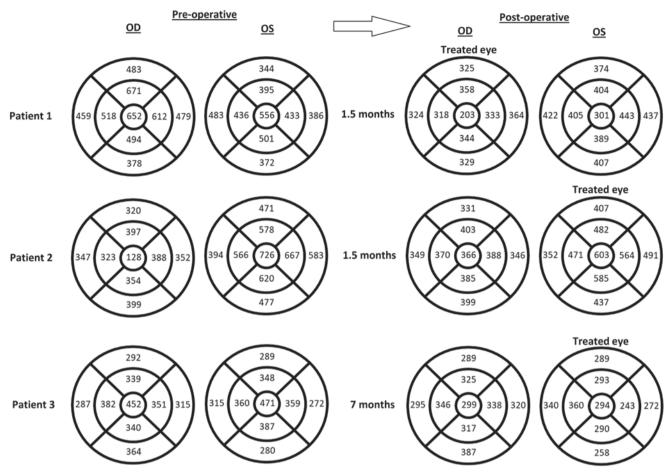

Figure 2. Macular thickness in microns of both eyes before and after unilateral dexamethasone intravitreal implantation.

intravitreal injection are avoided. Additionally, it has been shown that, compared with unilateral treatment, bilateral DEX implantation produces more marked increases in low-density lipoprotein cholesterol⁽³⁾. The reported bilateral effect can be convenient for patients who require such control, including those with a recent history (<6 months) of acute myocardial infarction.

It is unclear why DEX implantation affects the contralateral eye. It has been suggested that corticosteroid molecules may escape into the systemic circulation and subsequently reach the contralateral eye⁽⁸⁾. However, further studies are warranted to elucidate the underlying mechanism.

REFERENCES

- Lazic R, Lukic M, Boras I, Draca N, Vlasic M, Gabric N, et al. Treatment of anti-vascular endothelial growth factor-resistant diabetic macular edema with dexamethasone intravitreal implant. Retina. 2014;34(4):719-24.
- Pareja-Ríos A, Ruiz-de la Fuente-Rodríguez P, Bonaque-González S, López-Gálvez M, Lozano-López V, Romero-Aroca P. Intravi-

- treal dexamethasone implants for diabetic macular edema. Int J Ophthalmol. 2018;11(1):77-82.
- Valverde-Megías A, Cifuentes-Canorea P, Ruiz-Medrano J, Peña-Garcia P, Megias-Fresno A, Donate-López J, et al. Systemic effects of repeated intraocular dexamethasone intravitreal implant in diabetic patients: a retrospective study. Diabetes Ther. 2017; 8(5):1087-96.
- Bakbak B, Ozturk BT, Gonul S, Yilmaz M, Gedik S. Comparison of the effect of unilateral intravitreal bevacizumab and ranibizumab injection on diabetic macular edema of the fellow eye. J Ocul Pharmacol Ther. 2013;29(8):728-32.
- Jonas JB, Harder B, Kamppeter BA. Inter-eye difference in diabetic macular edema after unilateral intravitreal injection of triamcinolone acetonide. Am J Ophthalmol. 2004;138(6):970-7.
- Habot-Wilner Z, Sorkin N, Goldenberg D, Goldstein M. Bilateral effect of unilateral dexamethasone intravitreal implant in a case of noninfectious uveitic macular edema and vitritis. Retin Cases Brief Rep. 2015;9(2):151-3.
- Ciszewska J, Brydak-Godowska J, Kuźnik-Borkowska A, Kęcik D.
 The effect of a single intravitreal implantation of dexamethasone on the fellow eye in bilateral non-infectious uveitis case report.
 Eur Rev Med Pharmacol Sci. 2016;20(6):1003-7.
- 8. Sharma A, Sheth J, Madhusudan RJ, Sundaramoorthy SK. Effect of intravitreal dexamethasone implant on the contralateral eye: a case report. Retin Cases Brief Rep. 2013;7(3):217-9.